

A CASE REPORT IN THE
SESSION OF SLIDE SEMINAR
SLS1- GI-LIVER/PANCREAS

- ▣ CT guided FNAC of pancreas of a 55 year old male

R. DOMINGO FERNANDES
387

A

MEDICAL COLLEGE, GO
SOMATOM A
AB3 5 H-SP-CR VC12

2:03:33
6-JUN-1995
IMAGE 27



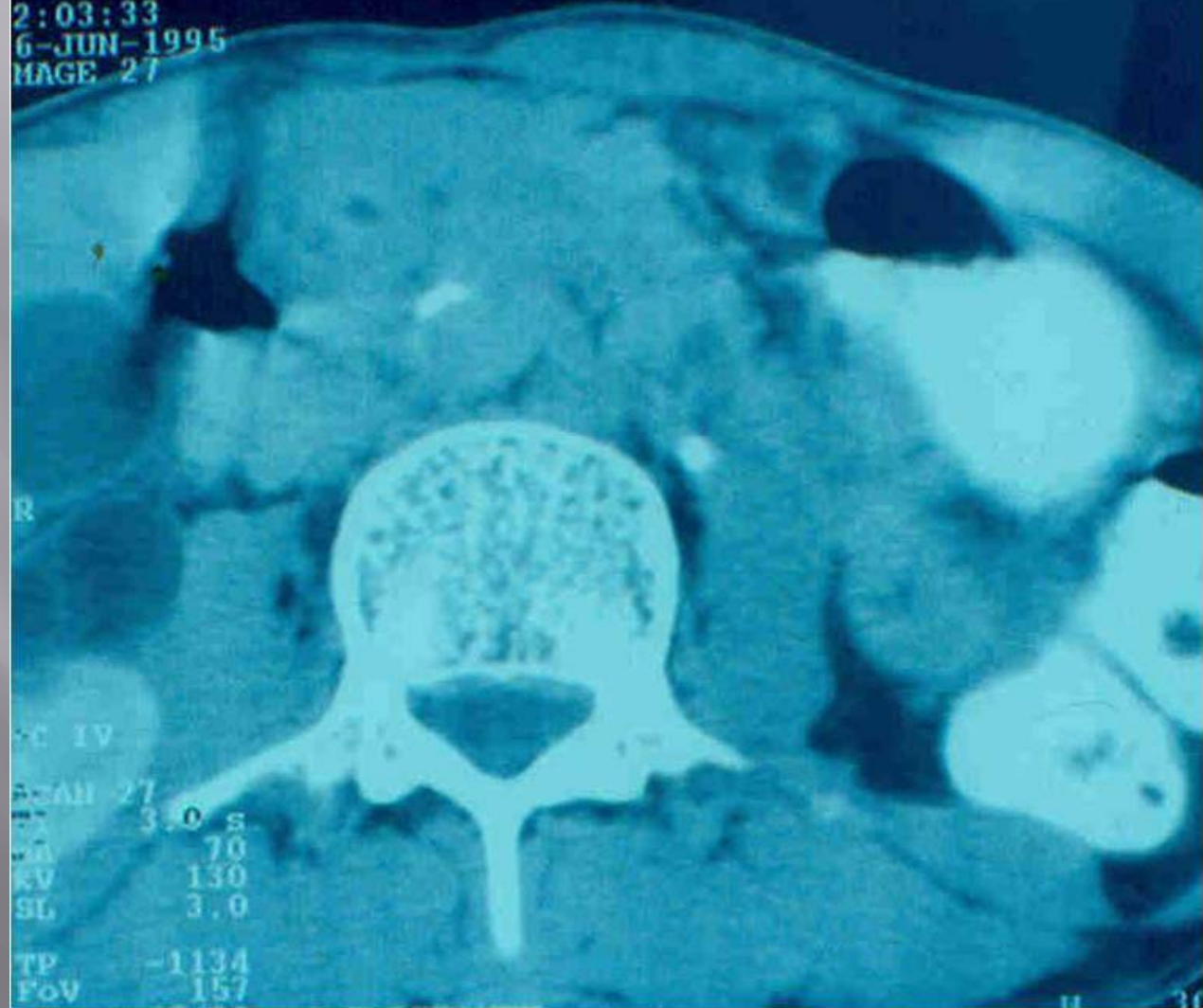

R

C IV

SCAN 27
3.0 S
70
KV 130
SL 3.0
TP -1134
FOV 157

31





